



Cystic Breast Mass

by

Nathash Kallichanda. M.D.

Cytology fellow

LAC-USC

HISTORY

- 44 y/o Hispanic female with a cystic left breast mass.
- 20 cc of clear serous fluid with slight greenish tinge was aspirated.
- No residual mass

Differential diagnosis of breast cyst

- Clear & yellow - Fibrocystic Change
- Turbid – Cystic papillary lesion
- Brown to bloody – cancer, Intracystic papilloma
- milky or opaque fluid – galactocele
- purulent - inflammation (mastitis or breast abscess),







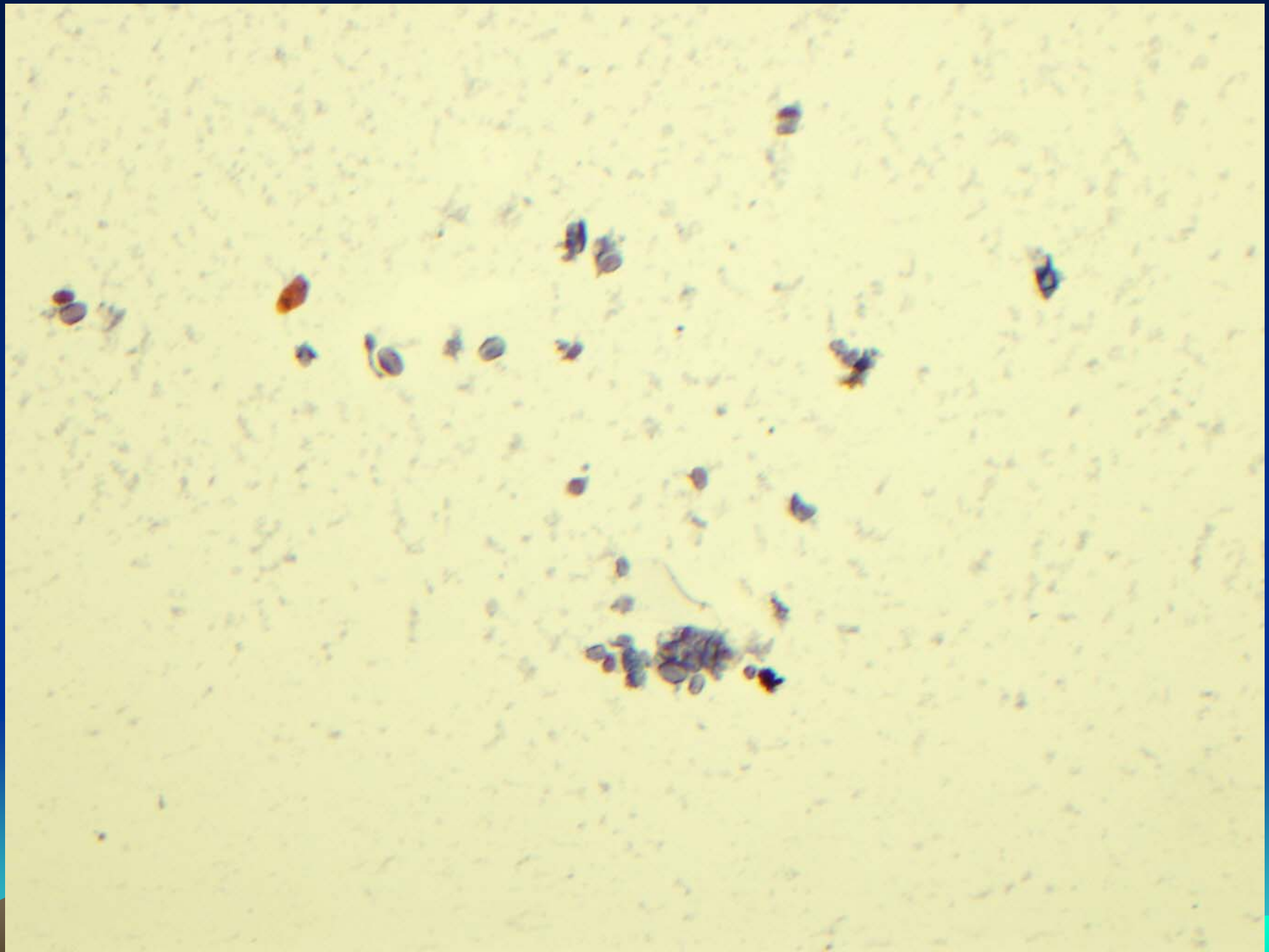

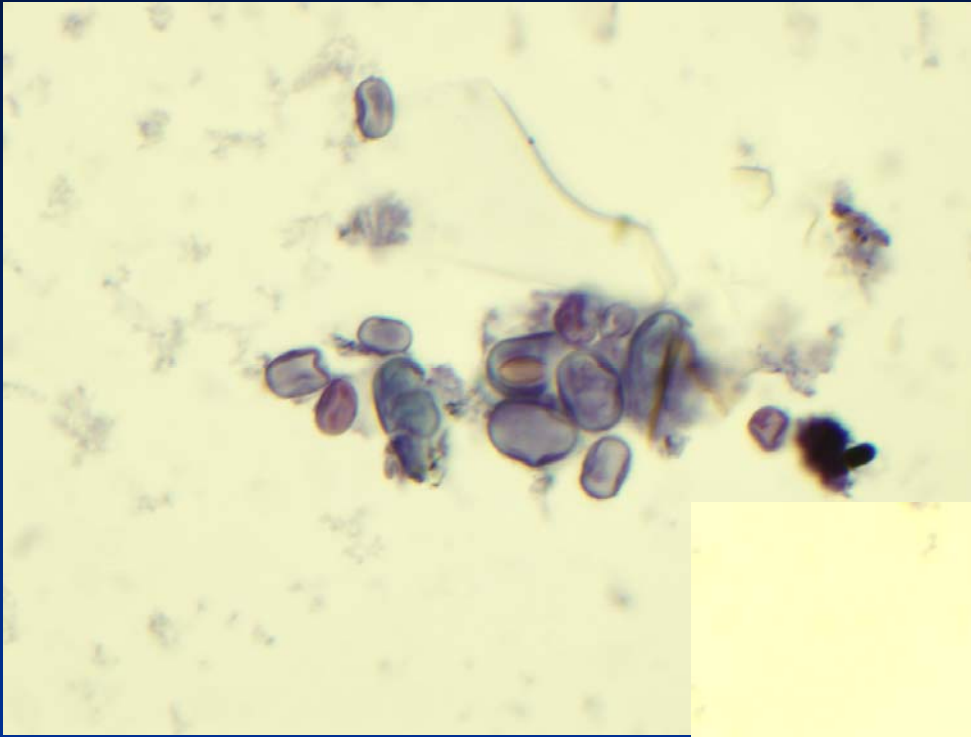

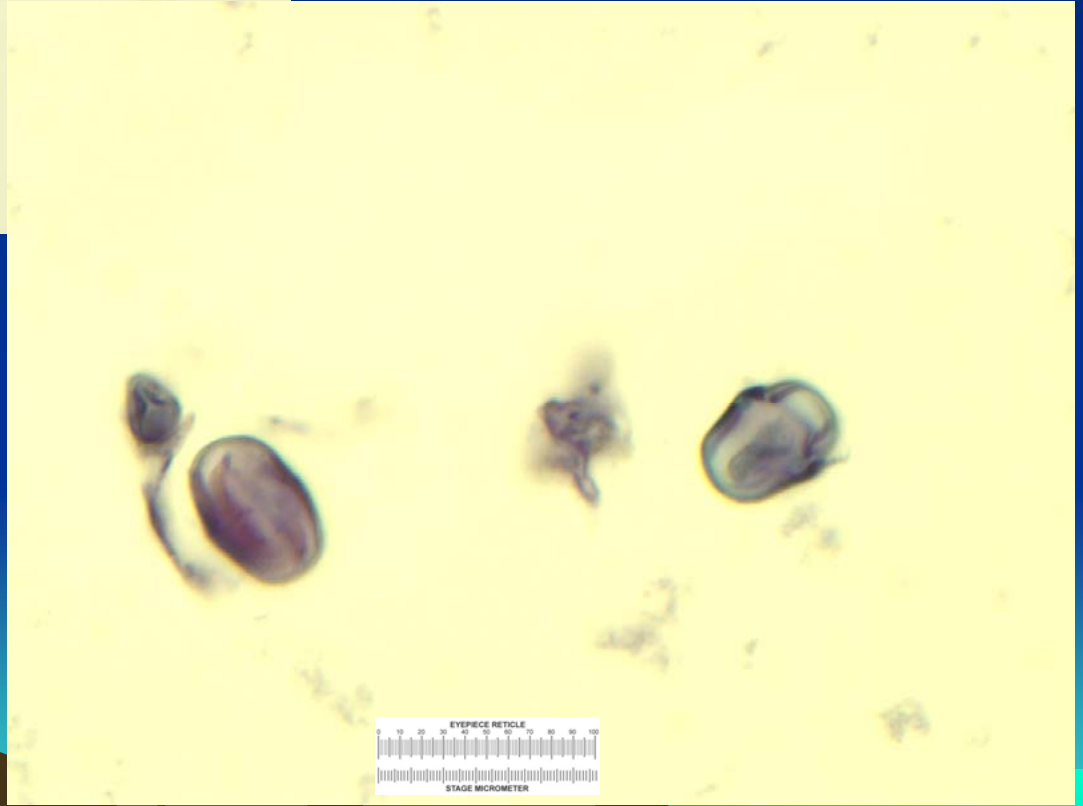

Paragonimus westermani Ova



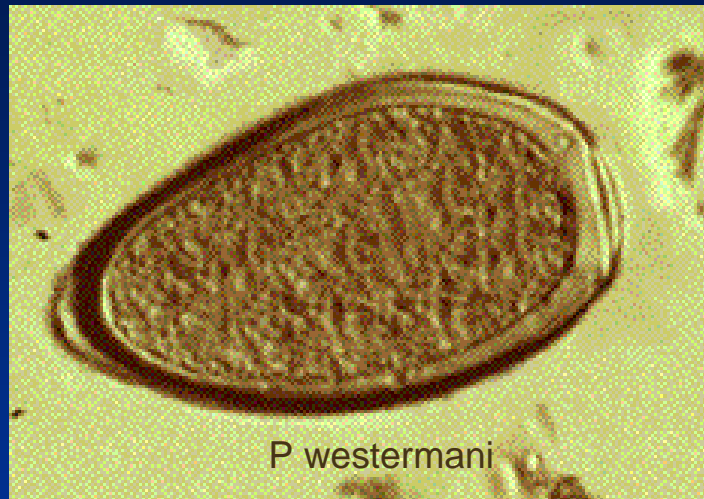

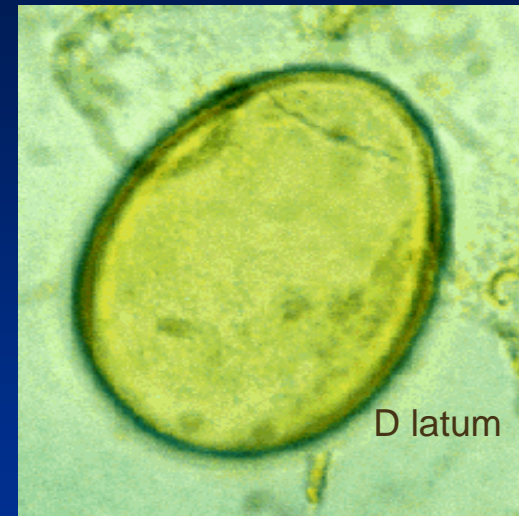

- The average egg size is 85 μm by 53 μm (range: 68 to 118 μm by 39 to 67 μm). They are yellow-brown, ovoidal or elongate, with a thick shell, and often asymmetrical with one end slightly flattened. At the large end, the operculum is clearly visible. The opposite (abopercular) end is thickened.

- Adult worms are pinkish-brown in color and bean-shaped (7 to 15 mm in length, 3 to 8 mm in width, and 3 to 5 mm in thickness).



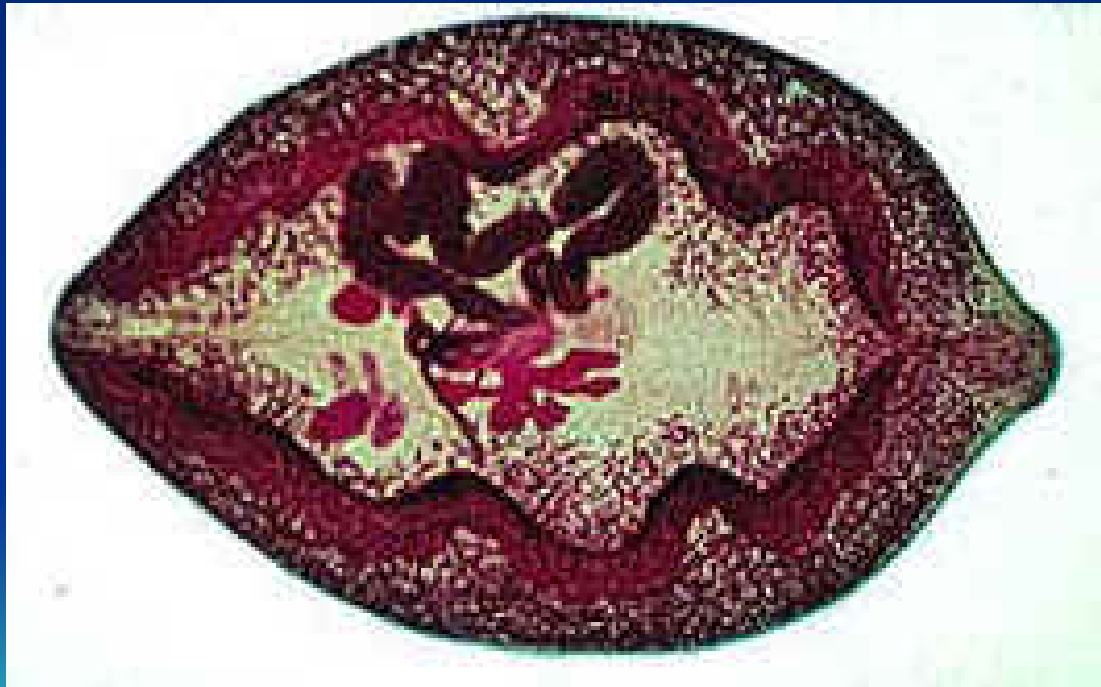

Other parasite in breast



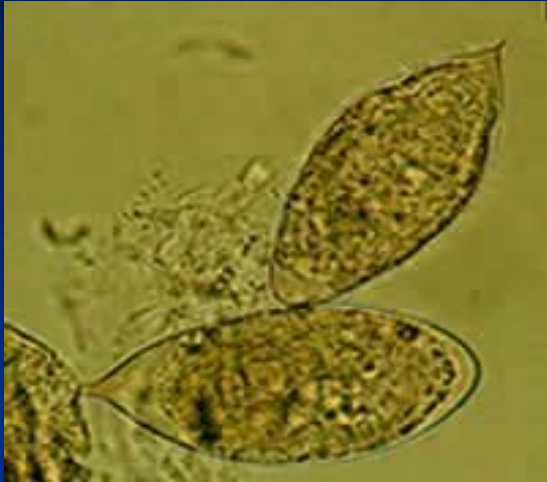

S Hematobium

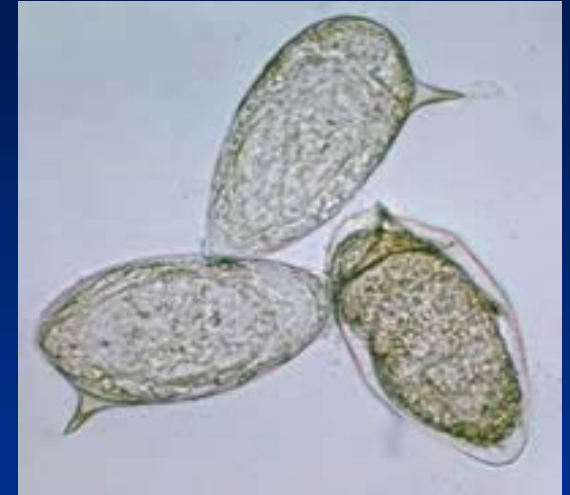

S Mansoni



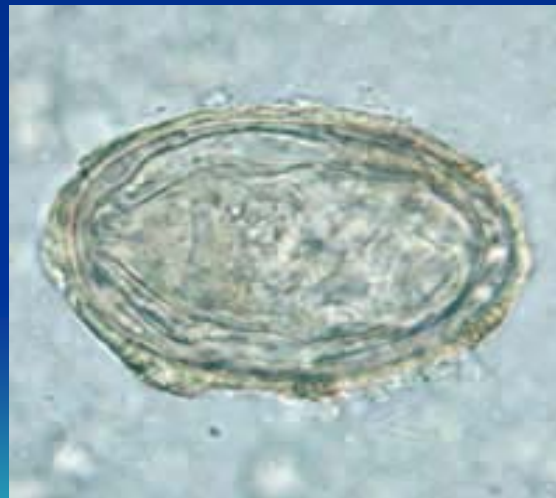

S Japonicum

Cysticercosis



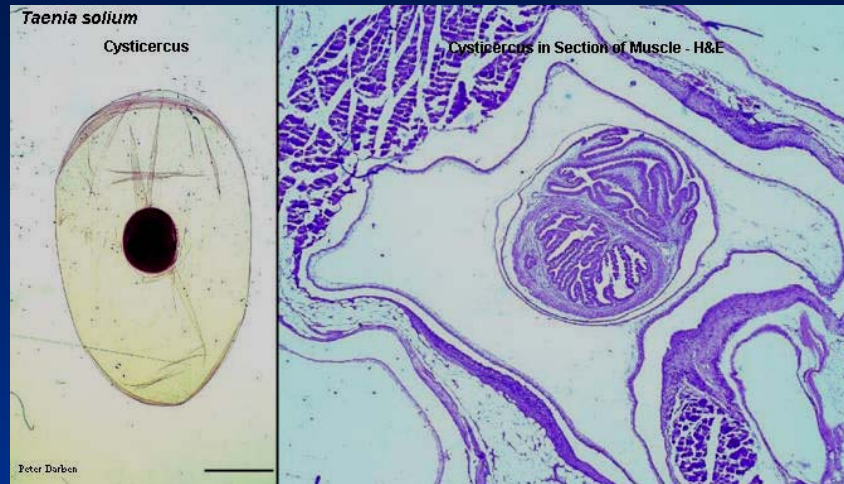

Microfilaria



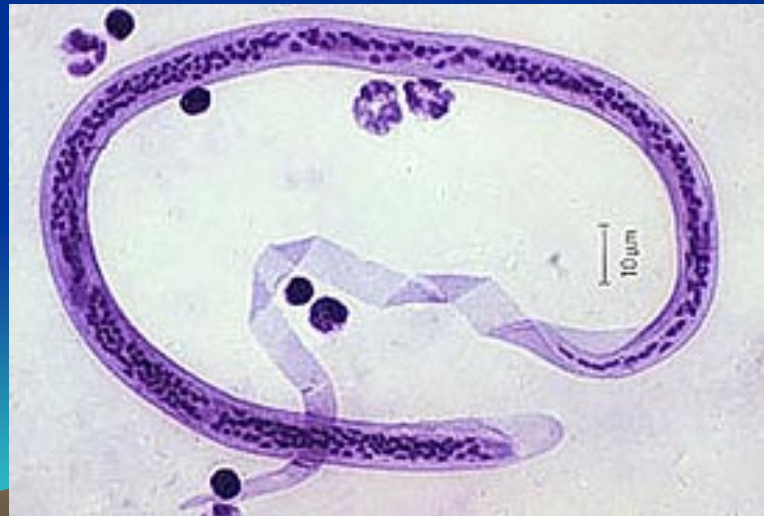

Diagnosis

- Ova of the genus Paragonimus (the oriental lung fluke).

Geographic distribution and mode of infection


- *Paragonimus westermani* is endemic in several Asian countries, East of Russia, West Africa, Central & South America.
- Human infections occur in areas where people consume improperly cooked freshwater crustaceans (crabs and crayfish) which contain the larvae (metacercaria) of *Paragonimus*



Life cycle of *Paragonimus westermani*



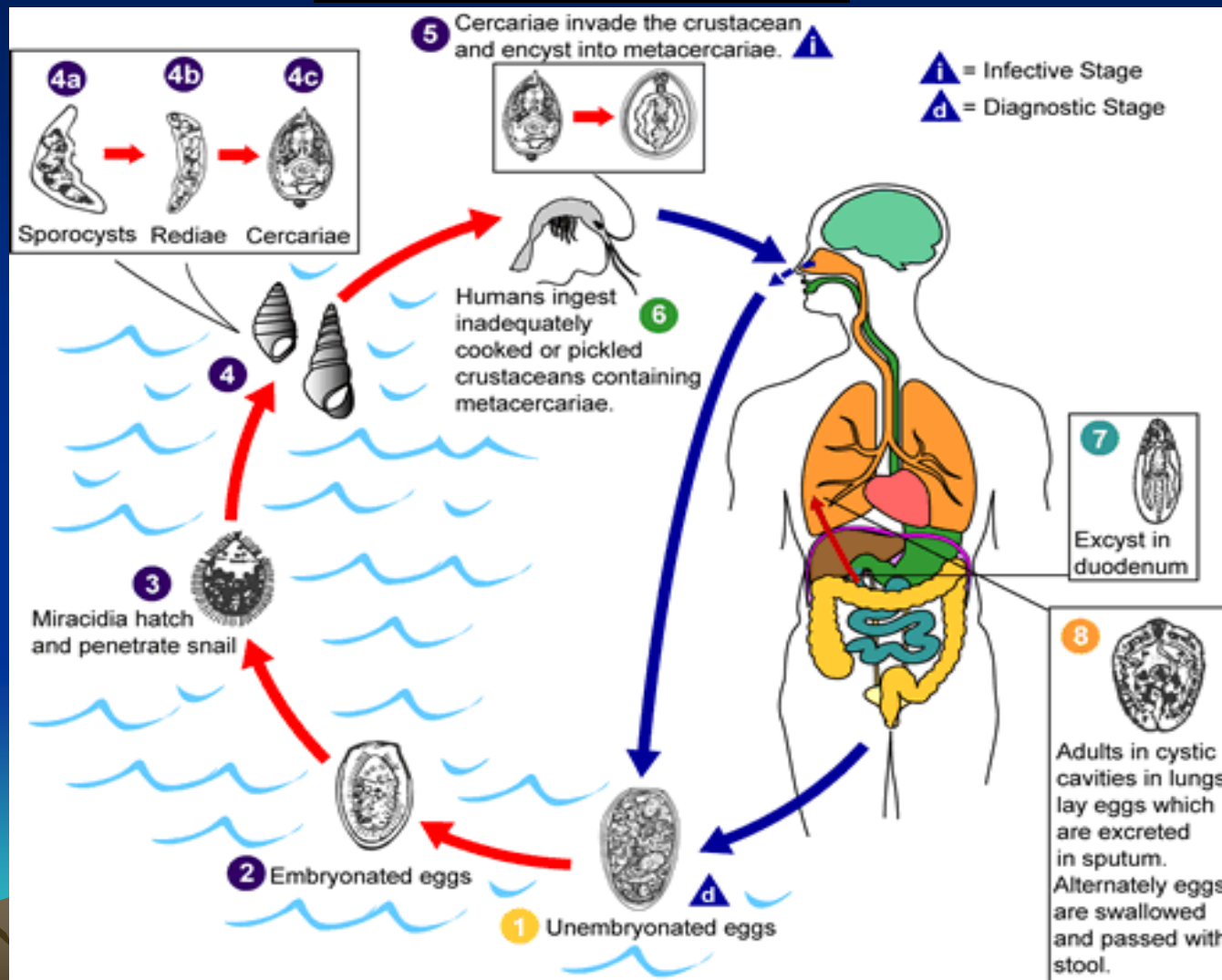

• Ectopic Paragonimiasis

- Brain
 - Subcutaneous tissue
 - Breast
 - Liver
 - Spleen
 - Omentum
 - Ovary
- 

Signs & Symptoms

- Nonspecific symptoms.
- Dry cough, Hemoptysis.
- Chest pain, Hydropneumothorax & pleural effusion.



Pathologic findings

- peripheral eosinophilia, leukocytosis, and elevated serum levels of total IgE.
- Eggs, Adult worms, As time passes, worms are surrounded by thick fibrous granuloma, necrotic, calcification.



Diagnosis

- Detection of eggs in feces is the diagnostic choice.
- Intradermal test - low specificity.
- Enzyme-linked immunosorbent assay (ELISA) and immunoblot are reliable in detecting specific IgG antibodies.
- Bx.



Treatment

- Praziquantel is a drug of choice with more than 95% efficiency.



Summary

- FNA - clear fluids - cytology
- Triple test
- Examine for residual mass
- Biopsy



References

- *Steven P. Fogel, M.D., Dr. Parakrama T. Chañdrasoma, M.D. Paragonimiasis in a cystic breast mass: Case report and implications for examination of aspirated cyst fluids. Diagnostic cytopathology vol 10, issue 3, pg 229-231*
- *K Sahai , K Kapila , K Verma. Parasites in fine needle breast aspirates—assessment of host tissue response. Postgraduate Medical Journal 2002;78:165-167*
- *CDC - Parasitic disease information*
- *Jun SY, Jang J, Ahn SH, Park JM, Gong G. Case report: Paragonimus of breast diagnosed by FNA. Acta Cytol. 2003 Jul-Aug;47(4):685-7.*
- *Lee YS, Ha SY, Cho HI, Kim IS. Case report: Breast mass as a manifestation of ectopic Paragonimiasis. Korean J Pathol. 1993 Dec;27(6):656-658.*
- *Demay- The art & science of cytopathology*